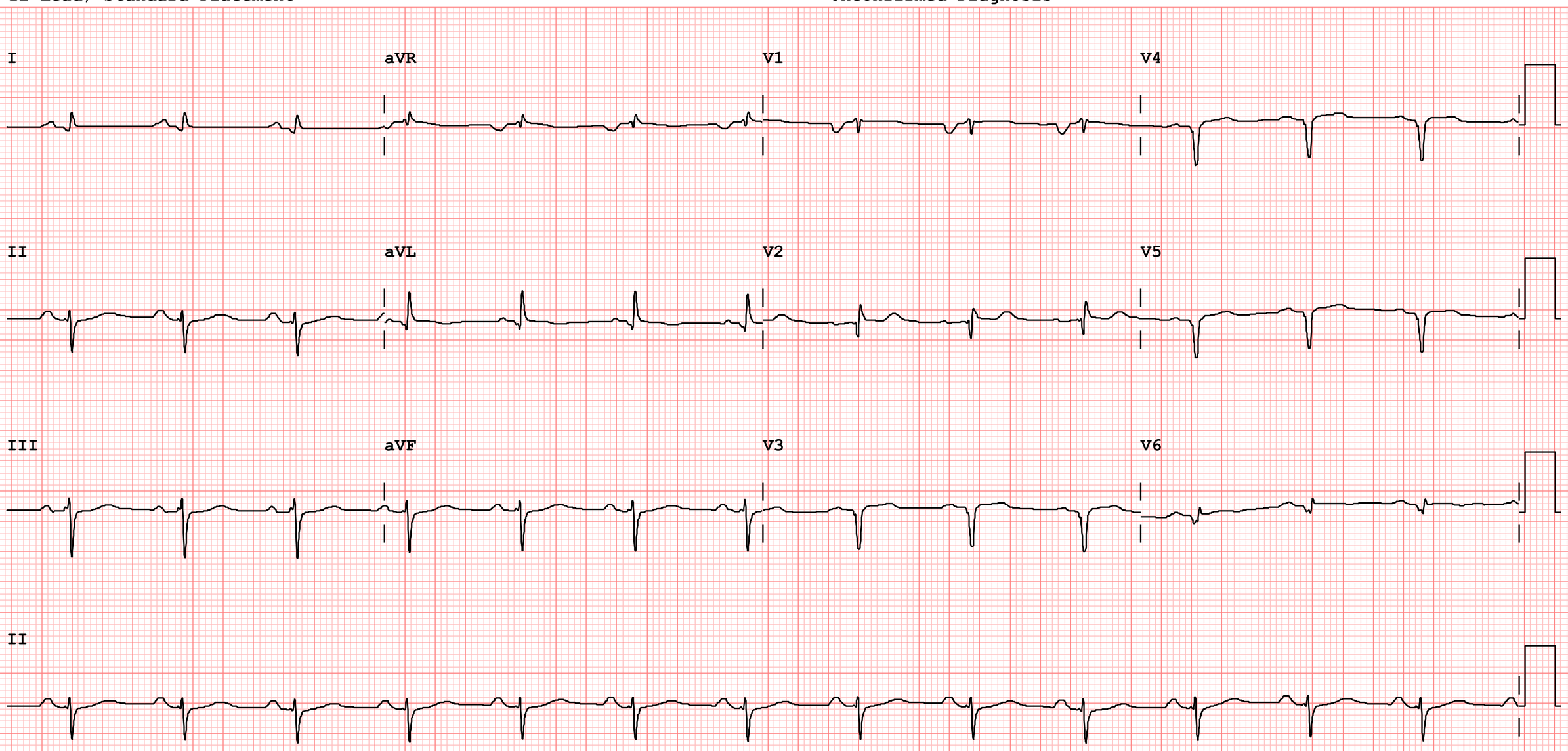
ANUMULAPELLI HARI 13/01/2024 16:20:23

56 Years Male SRINIVASA HEART CENTRE,HNK,WGL.

Rate	80	. SINUS RHYTHM	normal P axis, V-rate 50- 99
RR	750	. LEFT ATRIAL ENLARGEMENT	P, P'>60mS, <-0.15mV V1
PR	162	. LEFT ANTERIOR FASCICULAR BLOCK	axis(240,-40), init forces inf
QRSD	97	. ABNORMAL LATERAL Q WAVES	Q >35mS, V5 V6 I aVL
QT	365	. ANTERIOR INFARCT, OLD	Q >40mS, abnormal ST-T, V2-V5
QTcB	421	. BASELINE WANDER IN LEAD(S) V6	
QTcF	402		
--AXIS--			
P	44		
QRS	-59		
T	73		

- ABNORMAL ECG -

12 Lead; Standard Placement Unconfirmed Diagnosis



Device: Speed: 25 mm/sec Limb: 10 mm/mV Chest: 10.0 mm/mV F 60~ 0.15-150 Hz 100B CL P?